

OBTOČILA IN PREBAVILA
Označite strukture na slikah!

v. brachiocephalica

vena cava superior

desni atrij

pleura parietalis
pars
diaphragmatica



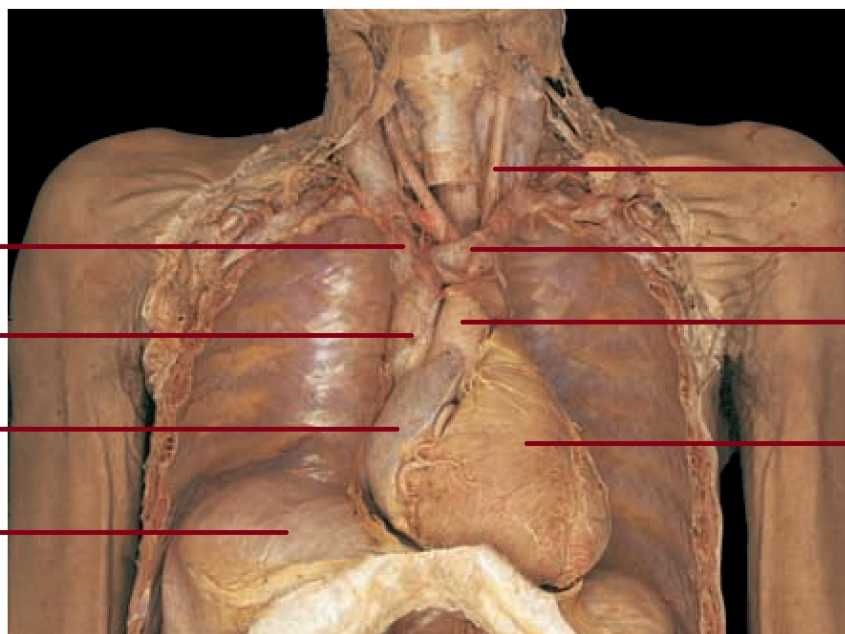

a. carotis communis

thymus

aorta

desni ventrikel

perikardij

aorta ascendens

desni atrij

a. coronaria dextra



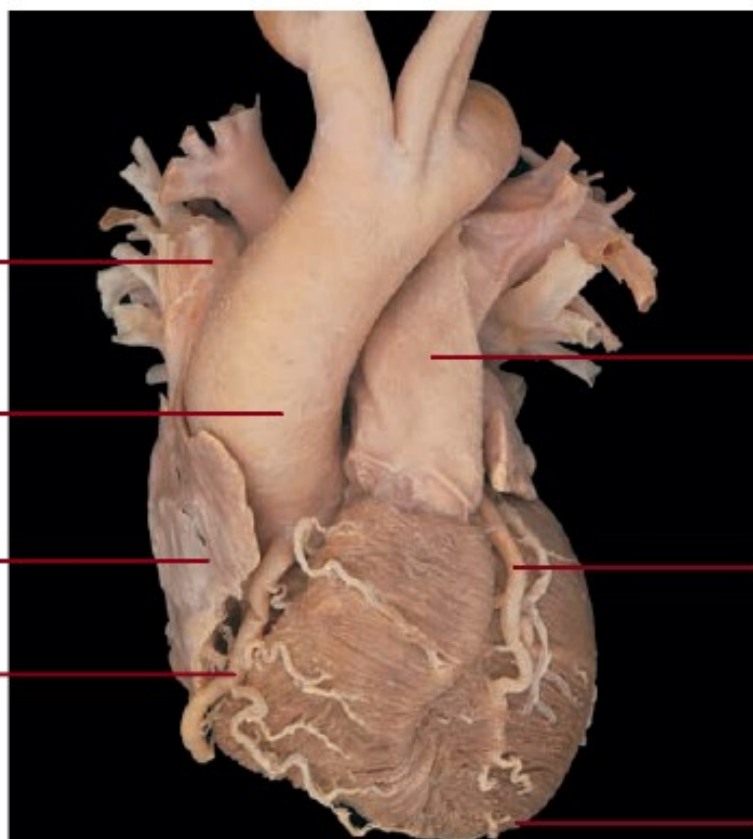

truncus pulmonalis

a. coronaria sinistra

apex cardis



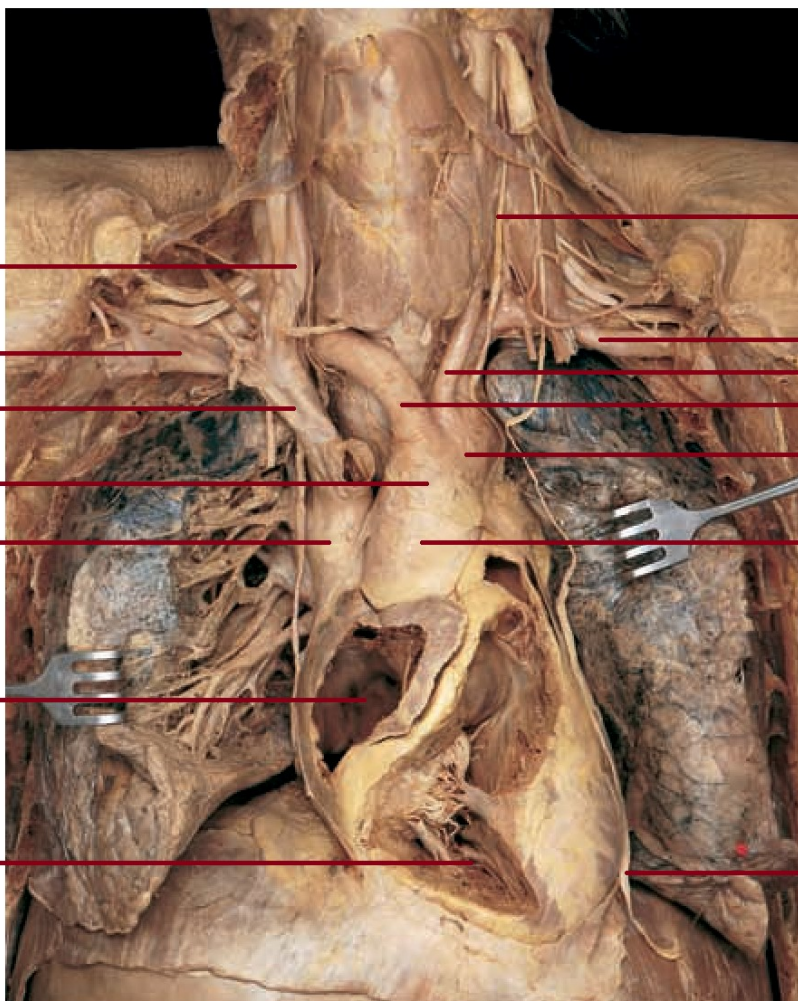

v. jugularis interna

v. subclavia

v. brachiocephalica dextra

aorta

v. cava superiore

desni atrij

desni ventrikel

n. vagus

a. subclavia sinistra

a. carotis communis

sinistra
truncus

brachiocephalicus

arcus aortae

aorta ascendens

n. phrenicus



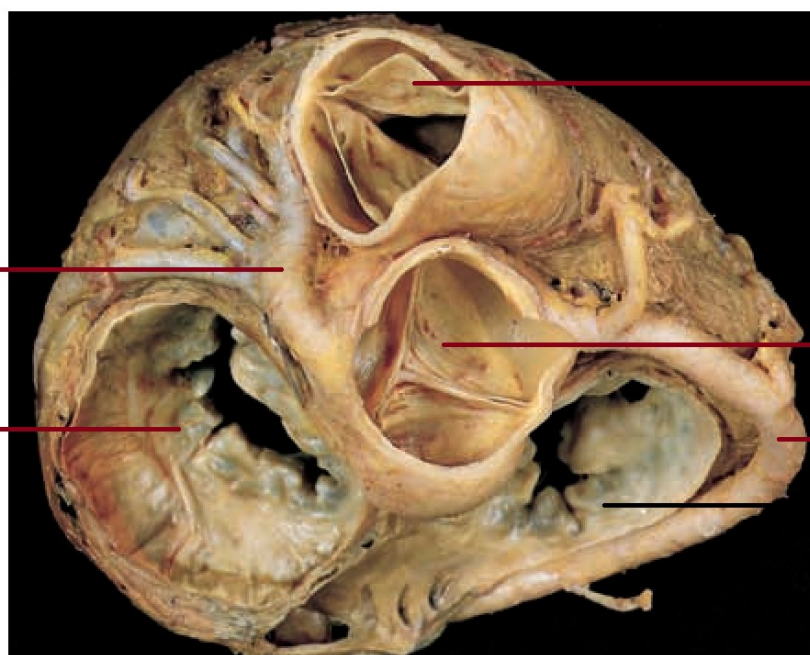

a. coronaria

valva
atrioventriculari
s sinistra

valva trunci
pulmonalis

valva aortae

a. coronaria dextra

valva
atrioventriculari
dextra





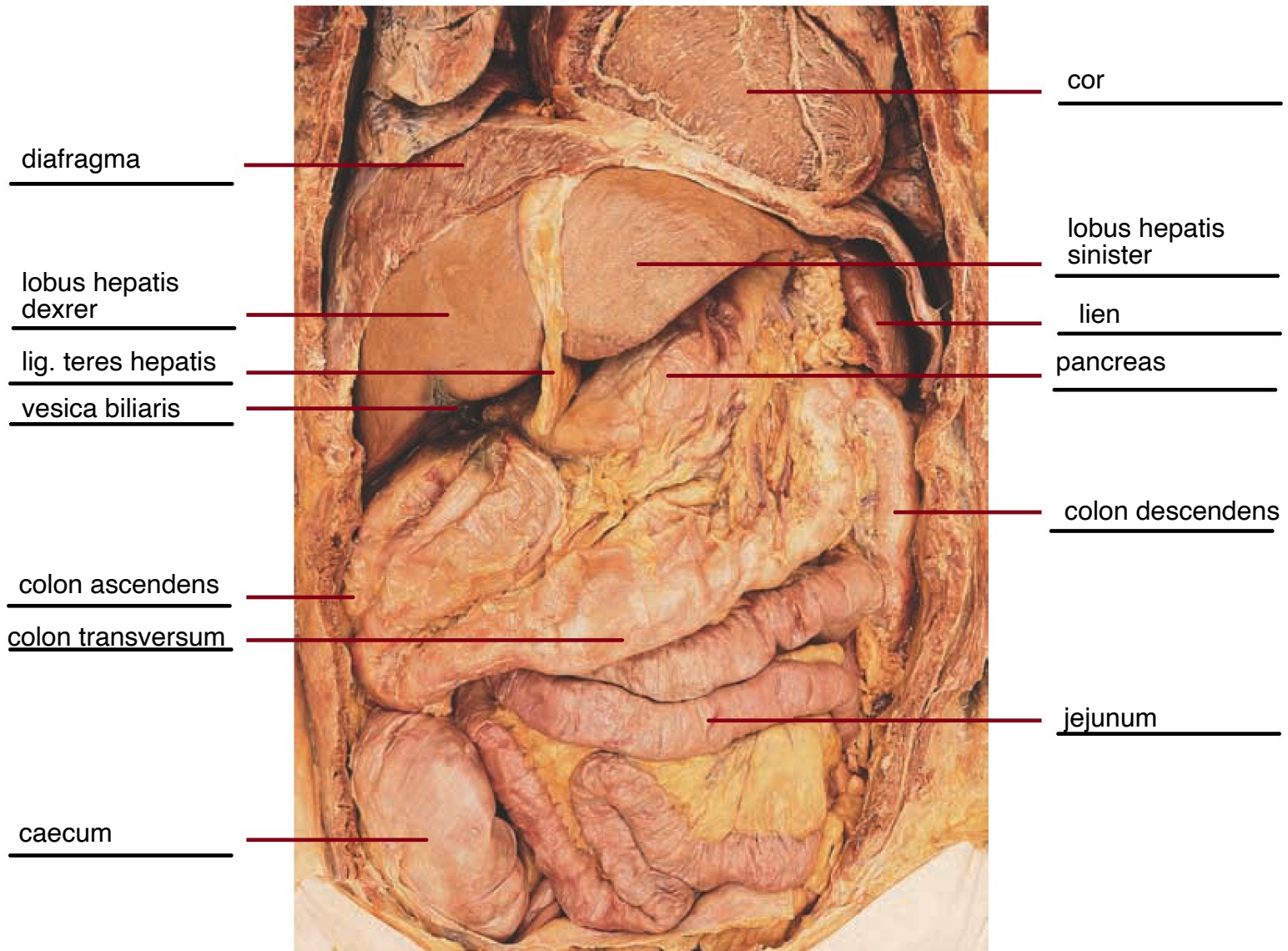

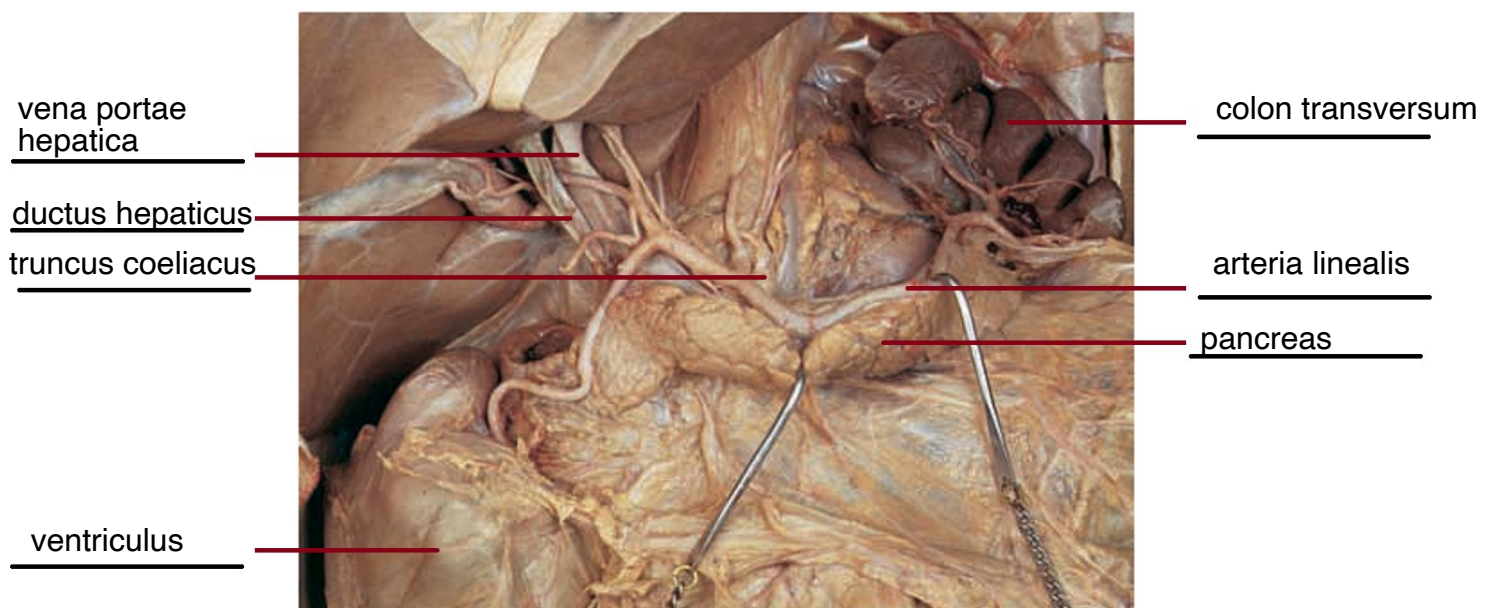

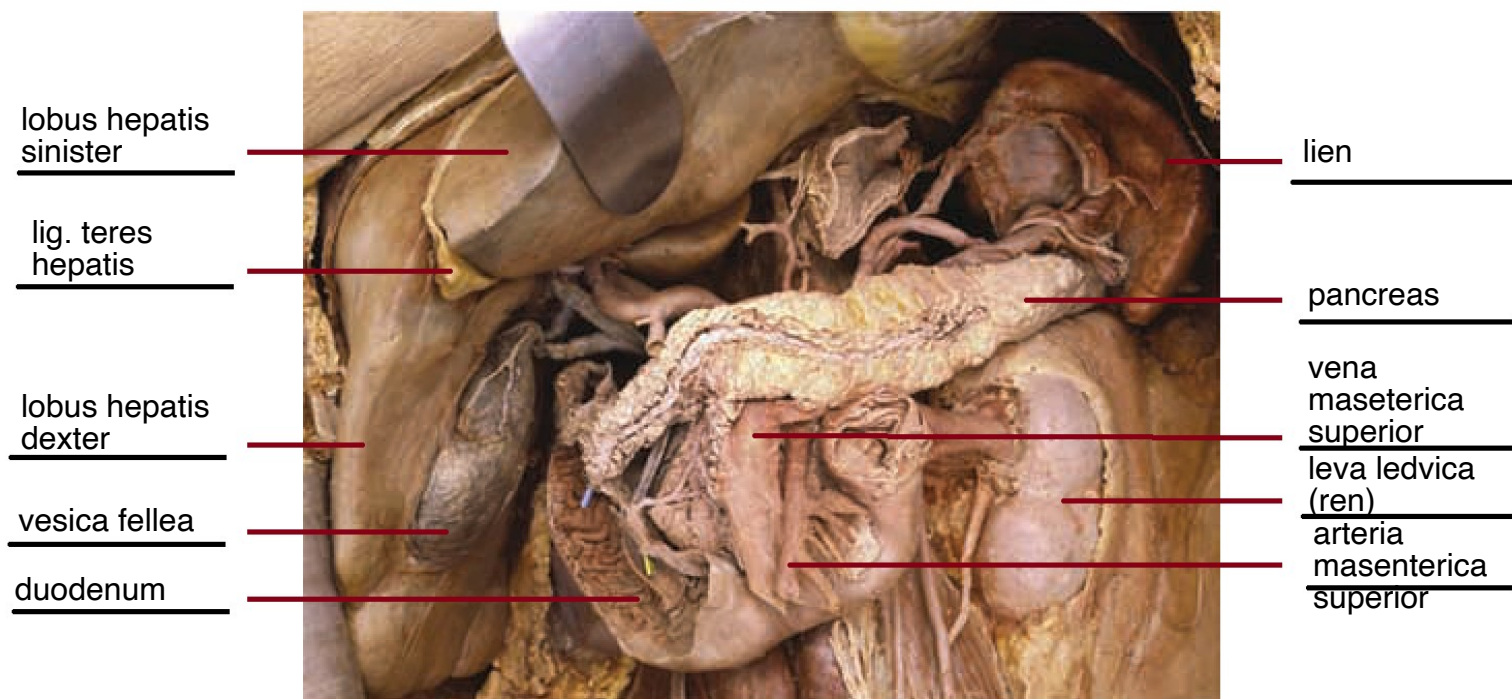

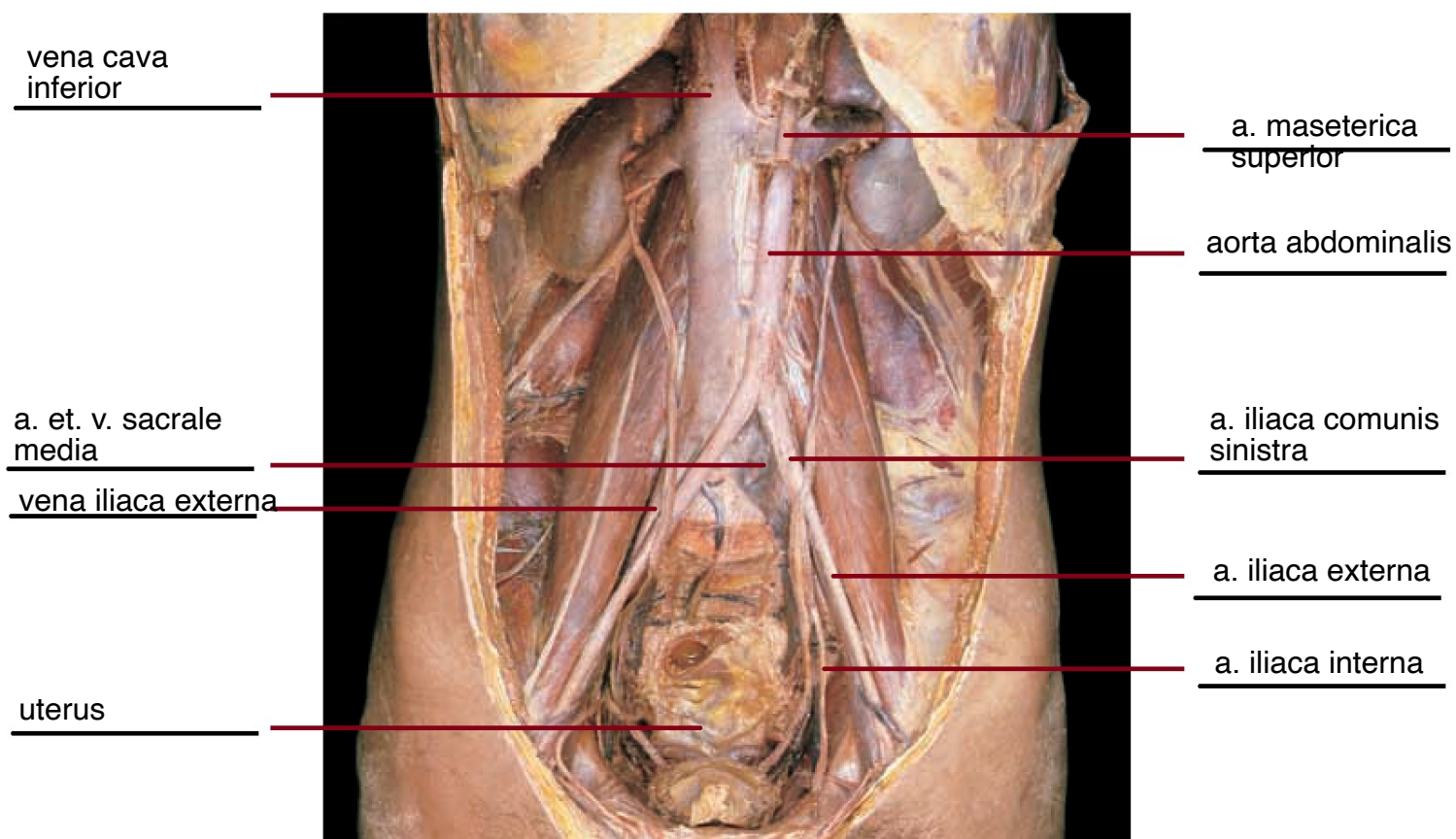

Poimenujte zobe na sliki!



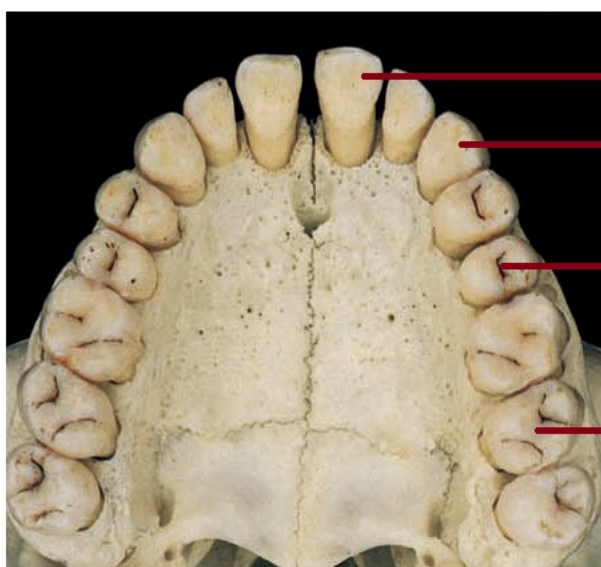

dens incisivus (1)

dens caninus (3)

dens premolaris (5)

dens molaris (7)

Označite strukture na sliki!



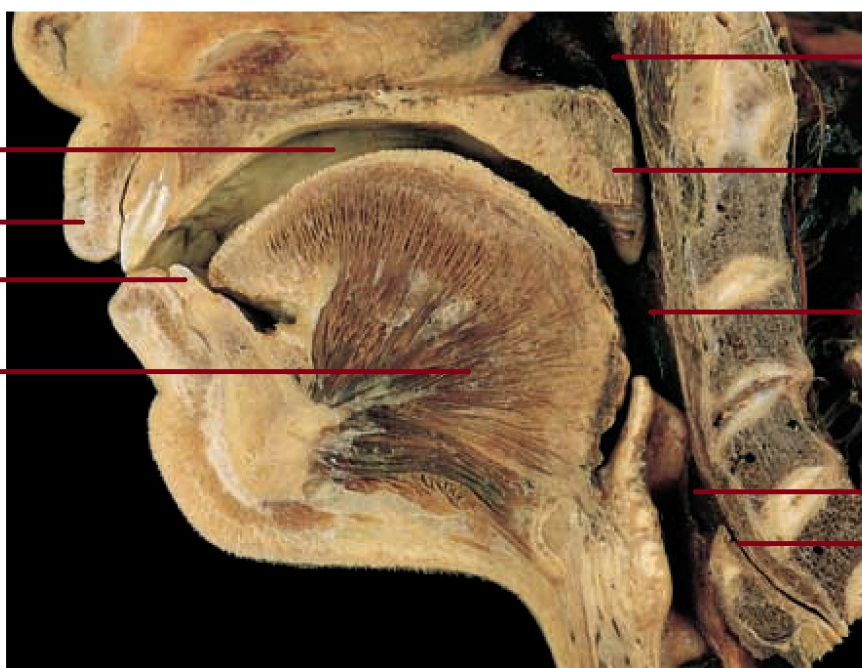

cavum oris

labium superius

dens

lingua

nasopharynx

palatinum molle

oropharynx

laryngopharynx

lamina cartilago cricoidea